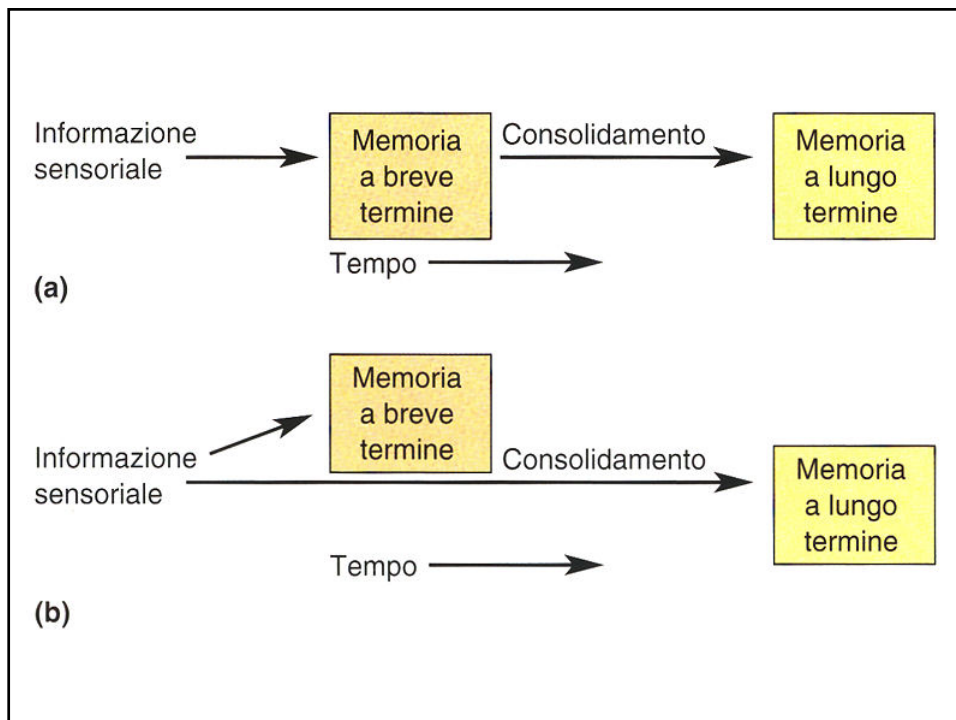
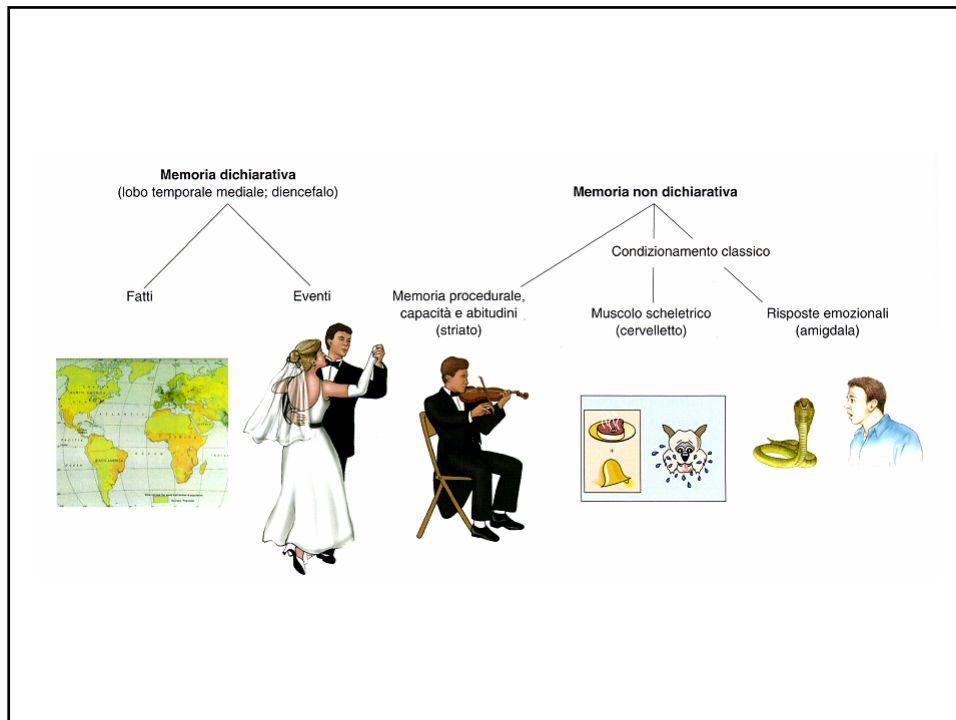
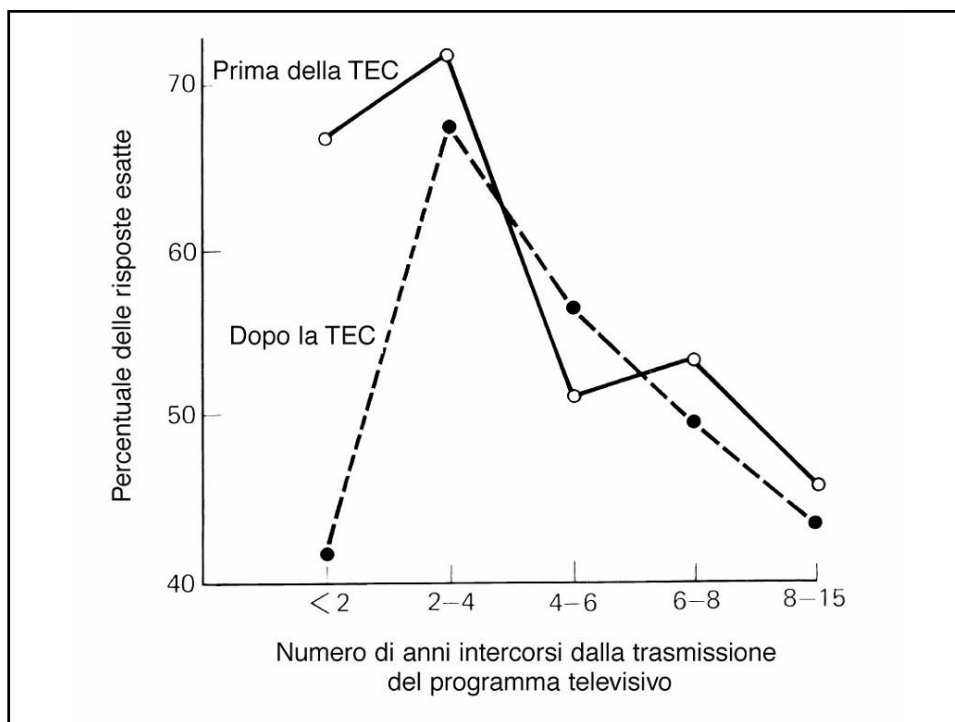
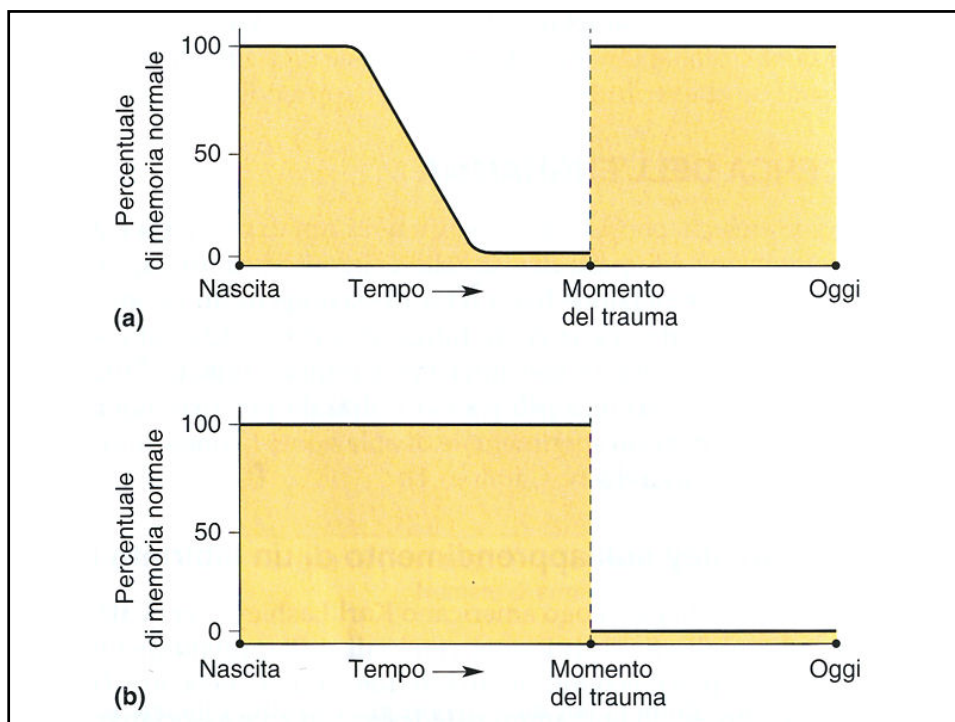
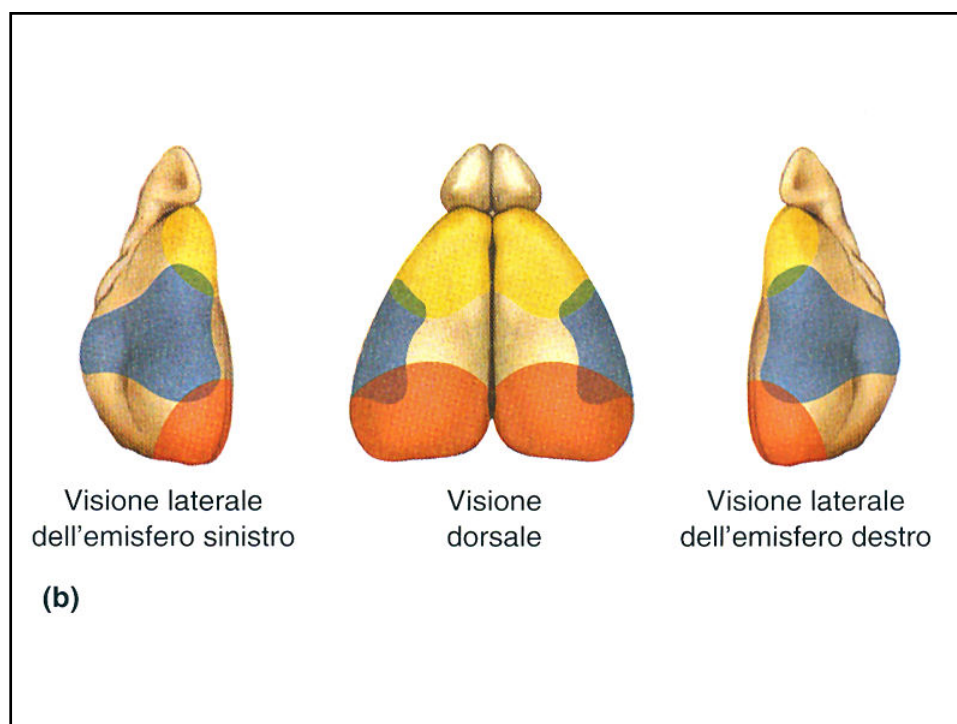
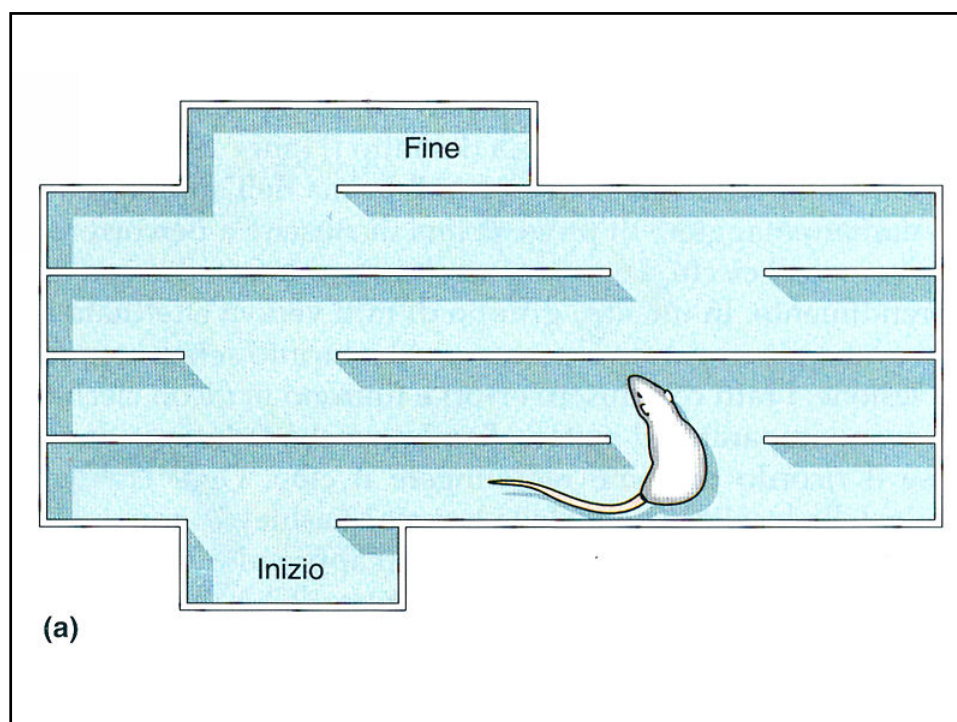
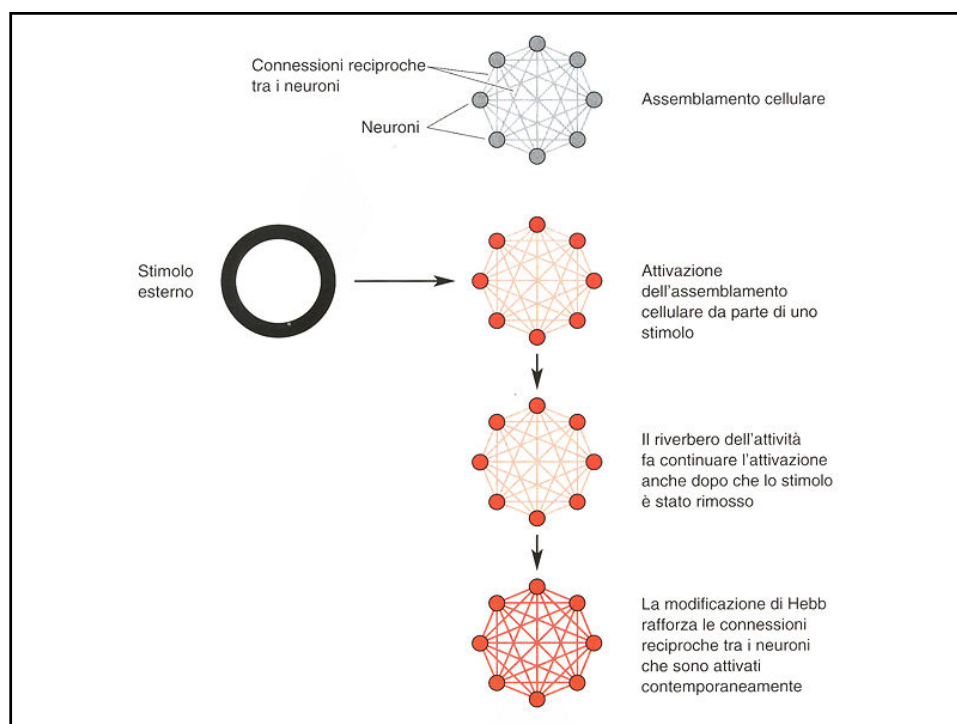
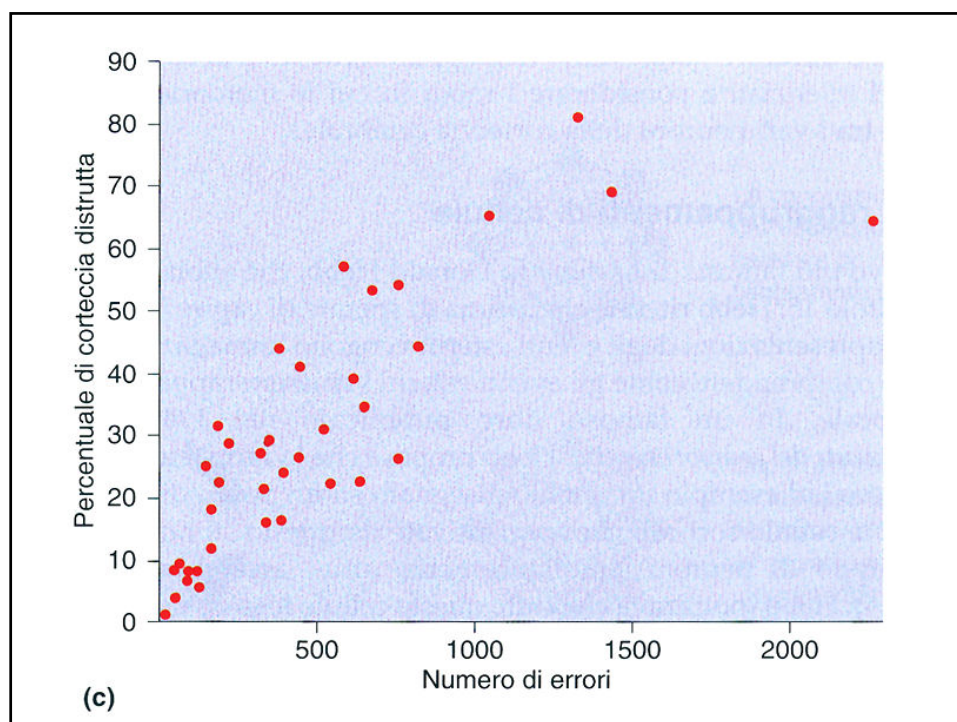
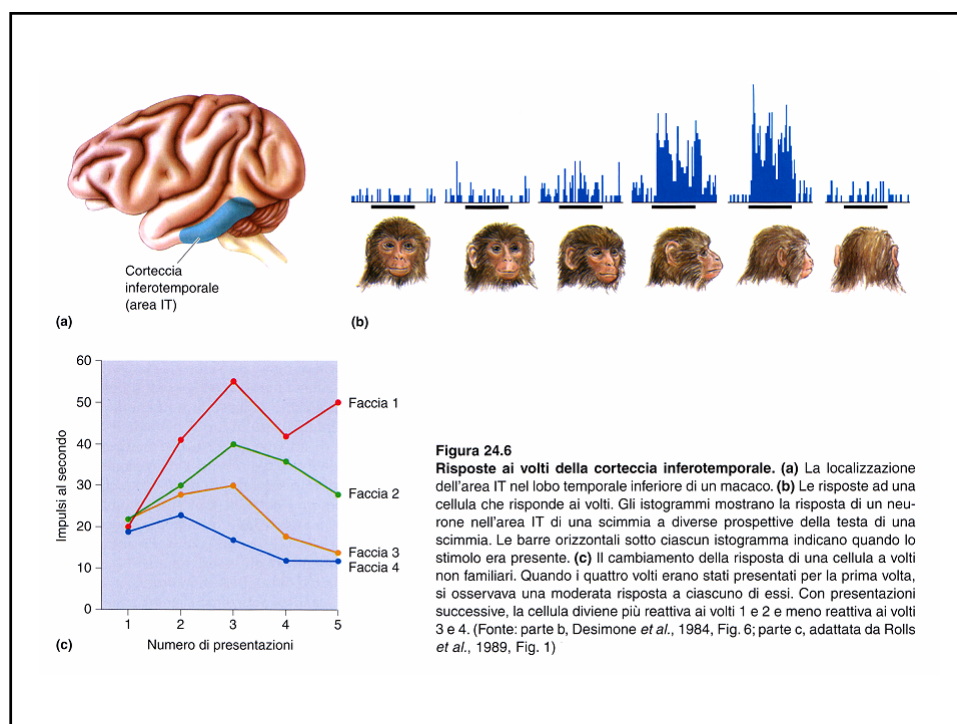
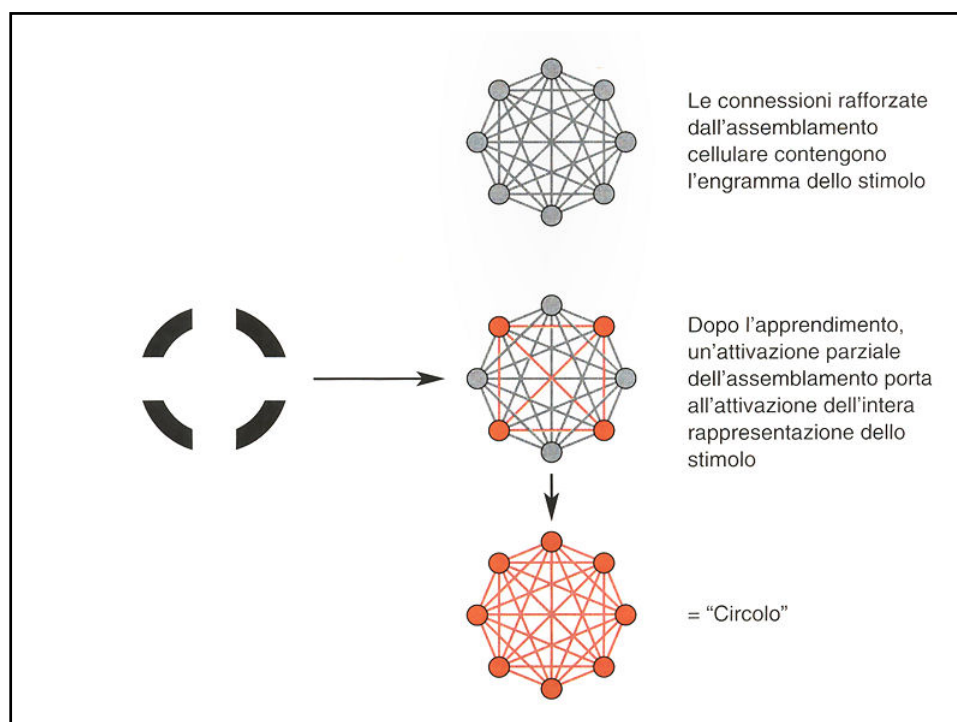


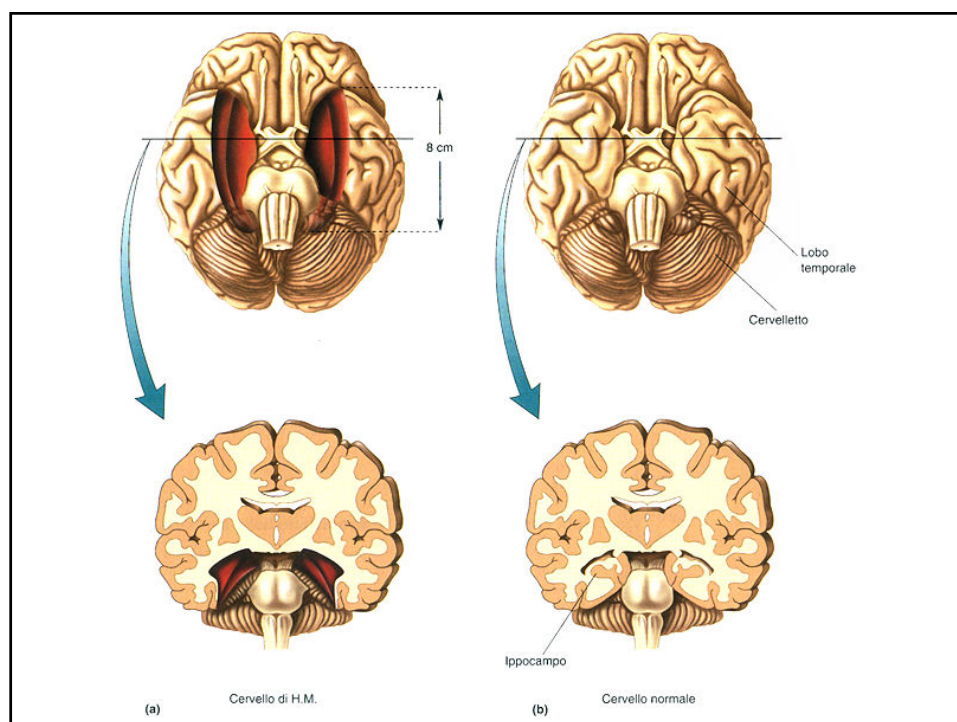
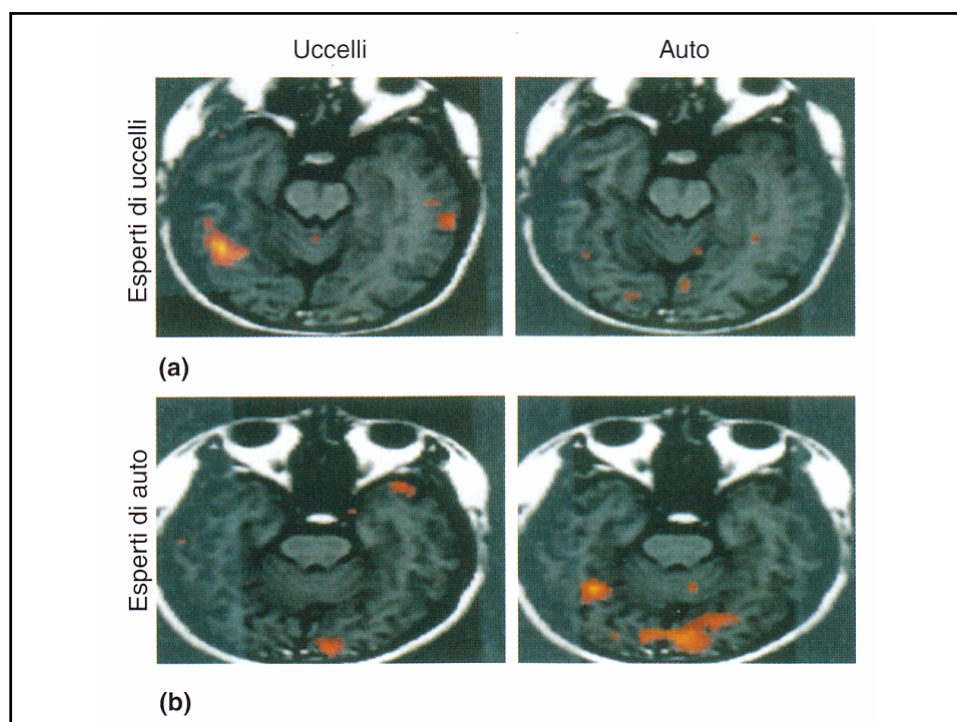


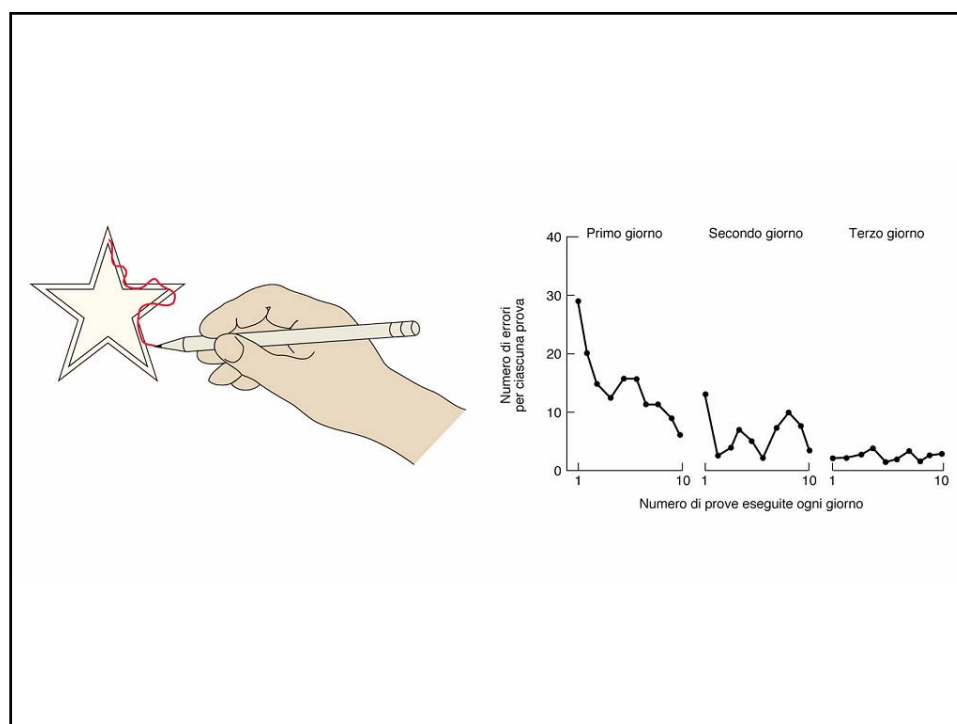
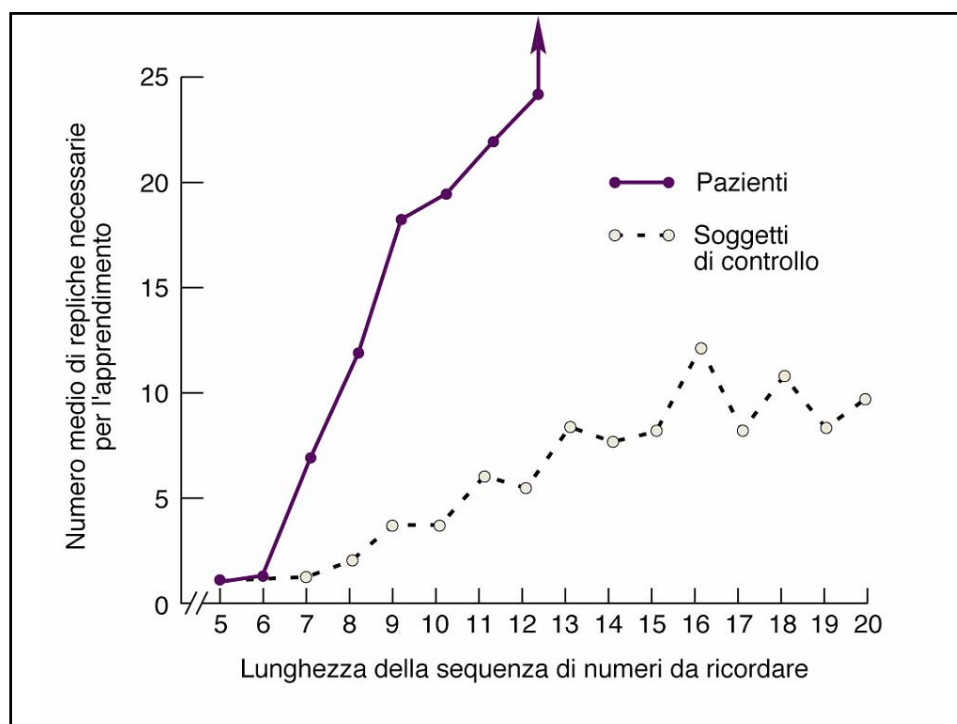












L'ippocampo

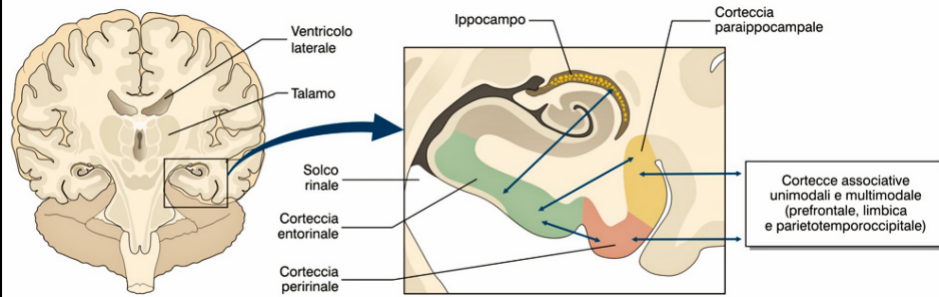

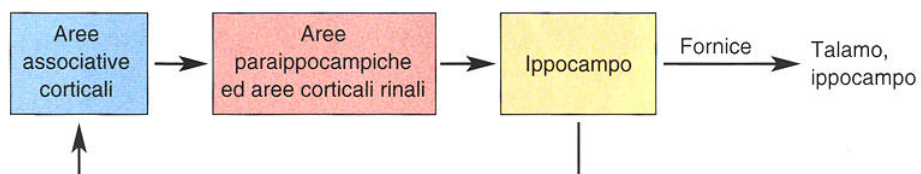

Figura 19.8
Il flusso di informazioni attraverso il lobo temporale mediale.



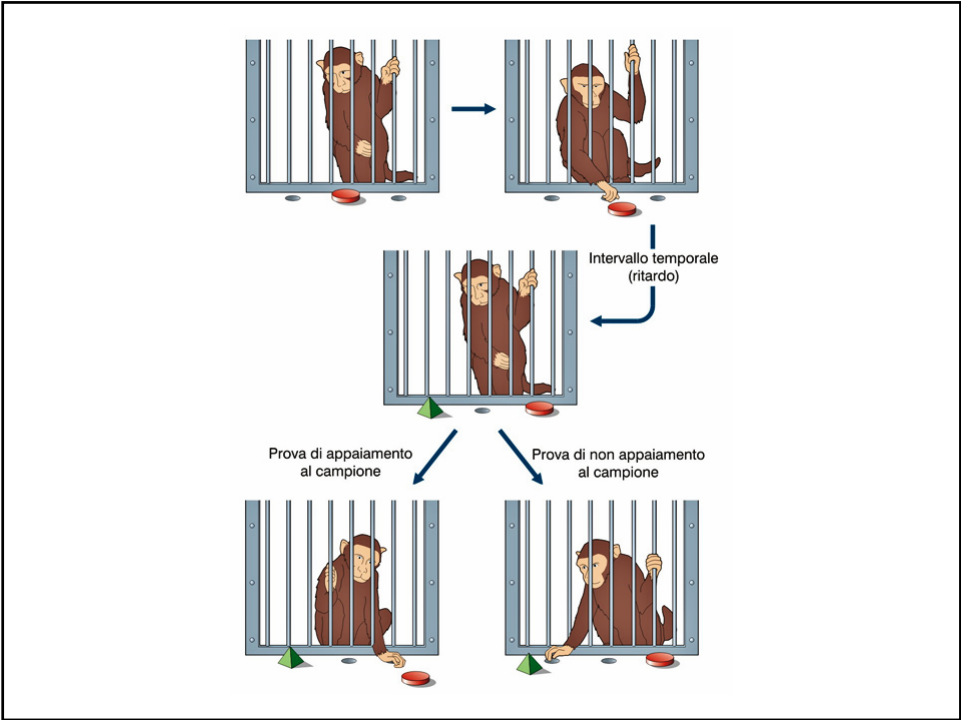

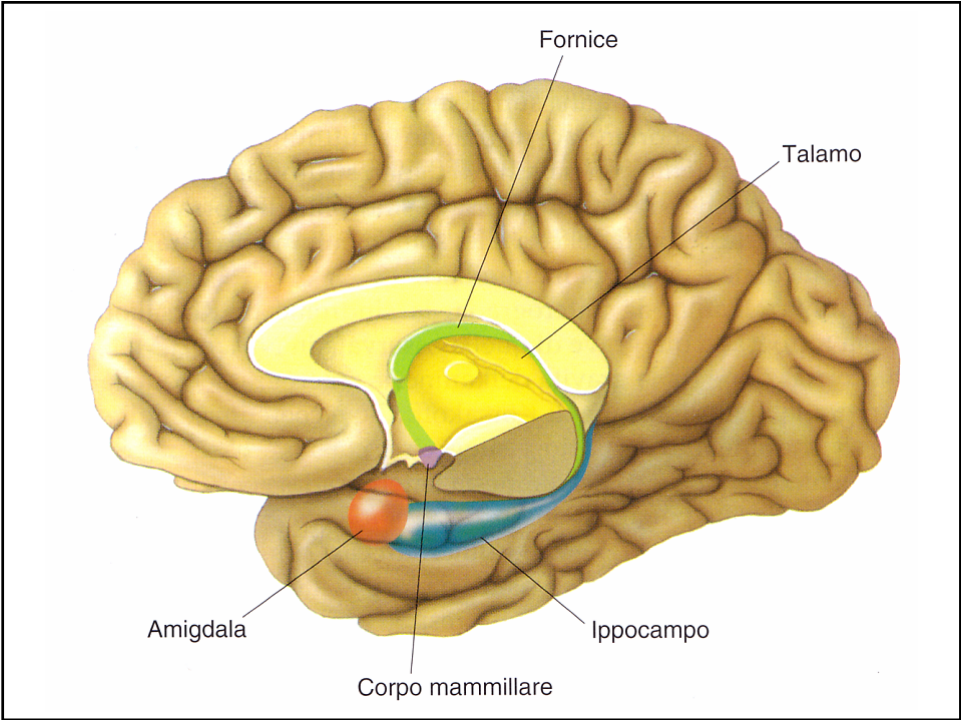

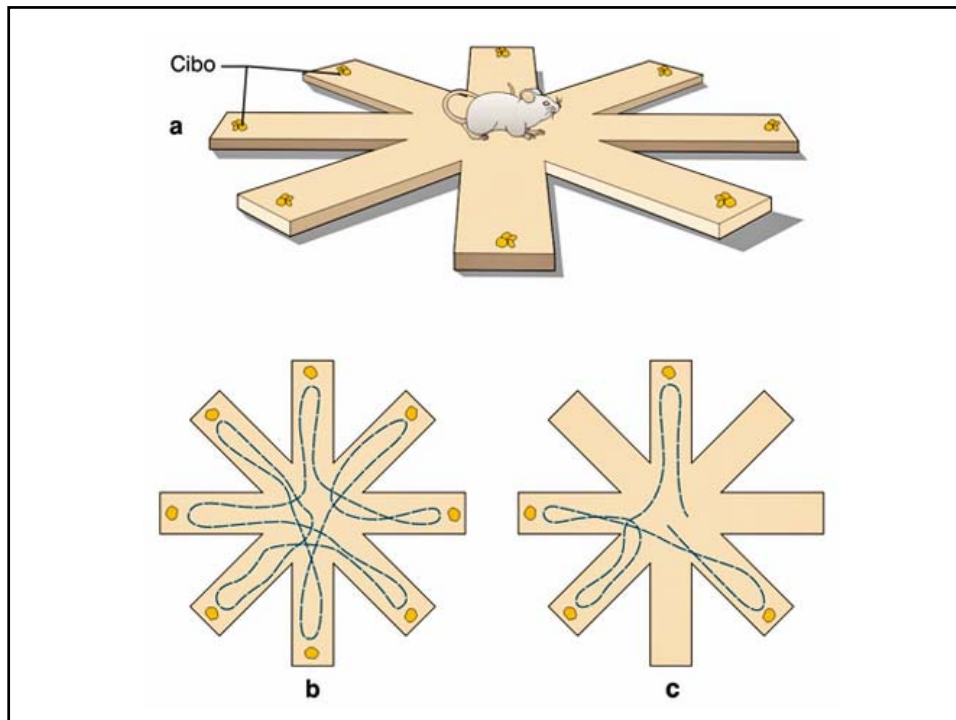

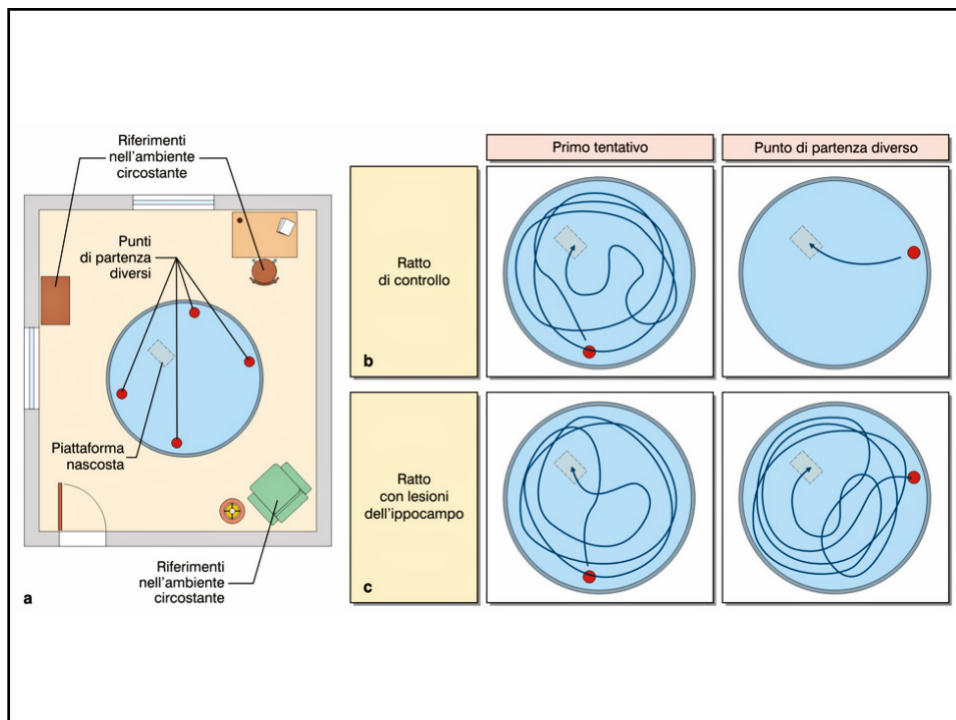

(a)

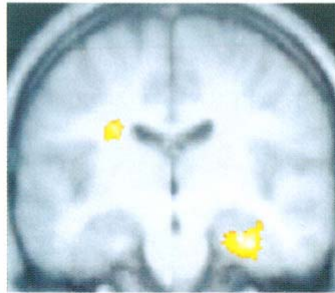

(b)

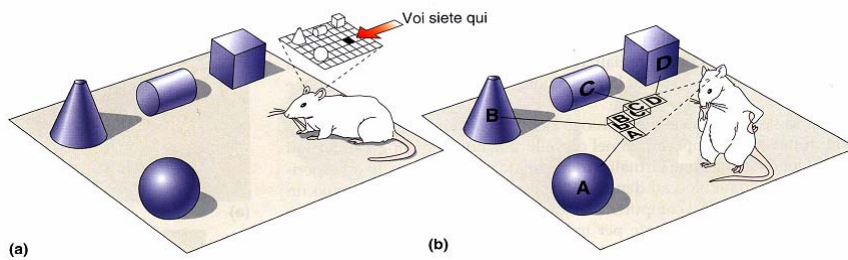

(a)

(b)







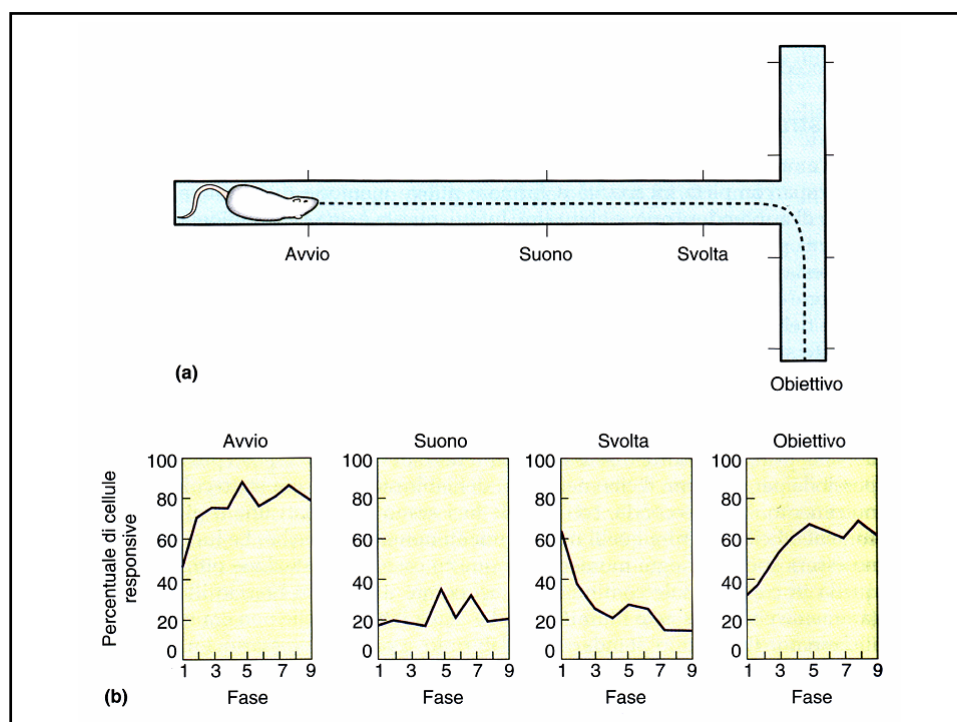

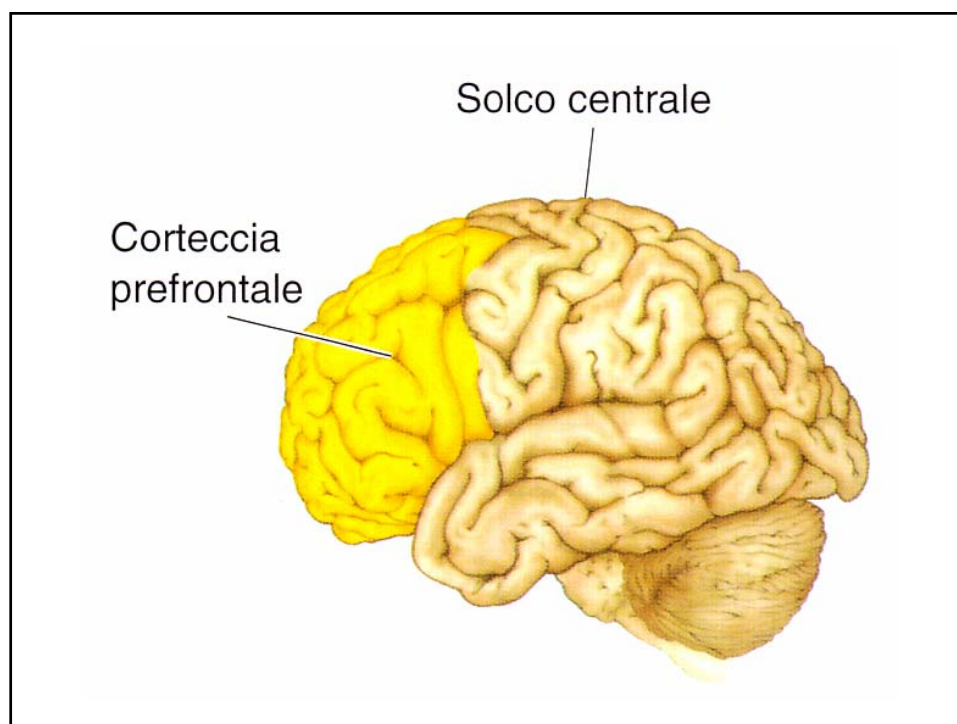

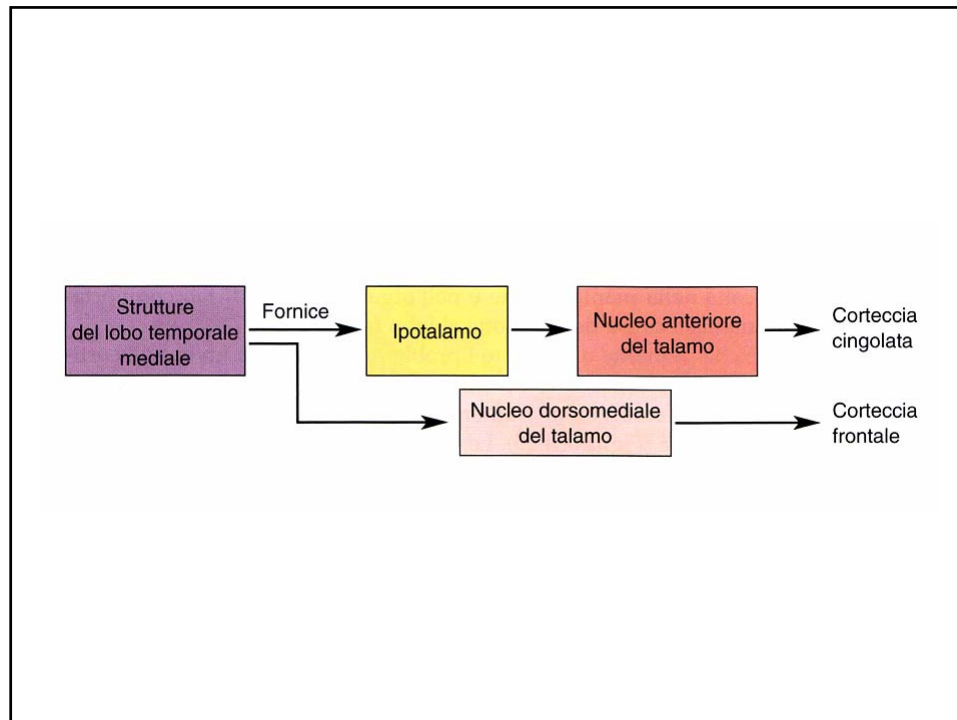

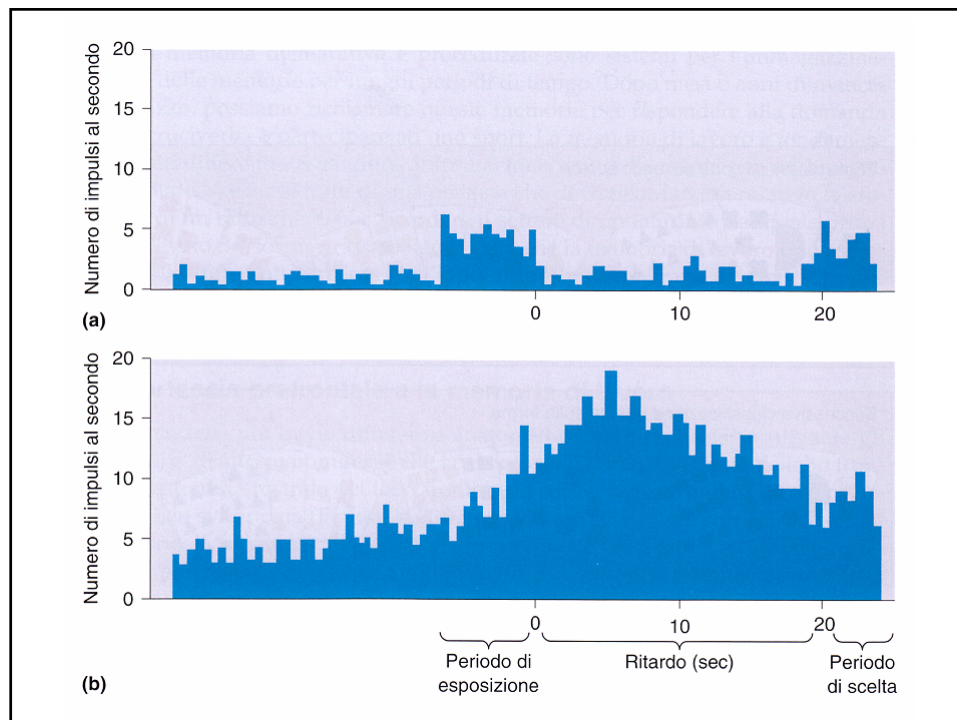

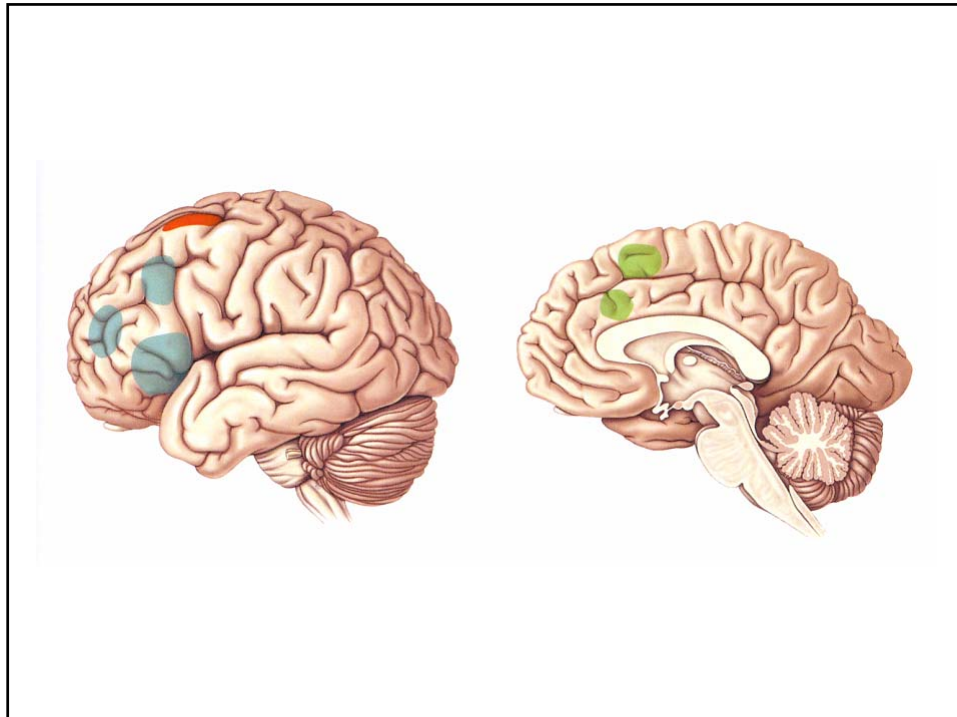

Struttura della memoria

